



Septic arthritis and osteomyelitis of the pubic symphysis – a retrospective study of 26 patients

Rehne Lessmann Hansen¹, Mats Bue^{1,2}, Anna Bertoli Borgognoni¹, and Klaus Kjær Petersen¹

¹Department of Orthopaedic Surgery, Aarhus University Hospital Palle Juul-Jensens Blvd. 99, 8200 Aarhus, Denmark ²Department of Clinical Medicine, Aarhus University Palle Juul-Jensens Blvd. 99,

8200 Aarhus, Denmark

Correspondence: Rehne Lessmann Hansen (rehnhans@rm.dk)

Received: 14 November 2021 - Revised: 6 February 2022 - Accepted: 11 February 2022 - Published: 25 February 2022

Abstract. Introduction: Septic arthritis and osteomyelitis of the pubic symphysis (SAS) are rare conditions with nonspecific symptoms leading to diagnostic delay and treatment. Aim: We draw awareness to this condition elucidating the diagnostic procedures, surgical intervention and antibiotic management. Methods: This entail a retrospective follow-up study of 26 consecutive patients, median age of 71 years (range: 48–89) surgically treated for septic arthritis of the pubic symphysis between 2009 and 2020. Patient files, diagnostic imaging and bacterial cultures were evaluated. Results: Before diagnosed with SAS, 21 of the patients had previous pelvic surgery (16 due to malign conditions, 5 due to benign conditions), while 5 of the patients were not previously operated. Median follow-up period after SAS surgery was 18.5 months (range: 8 to 144.5 months). Dominating symptoms were severe suprapubic/pubic pain (n = 26), gait difficulties (n = 10) and intermittent fever (n = 9). Diagnostic delay was between 1 and 12 months. The diagnostic imaging included magnetic resonance imaging (MRI) (n = 24), computer tomography (CT) (n = 17) and/or PET-CT (n = 10), predominantly displaying bone destruction/erosion of the symphysis (n = 13), abscess (n = 12) and/or fistula (n = 5) in the adjacent muscles. All patients underwent surgical debridement with resection of the symphysis and received a minimum of 6 weeks antibiotic treatment. Fourteen patients presented with monocultures and 4 patients with polycultures. Five patients underwent at least one revision surgery. Twenty-three patients experienced postoperative pain relief at 6 weeks follow-up, and 19 patients were ambulant without walking aids. Conclusion: SAS are rare conditions and should be suspected in patients with infection, pubic pain and impaired gait, especially after pelvic surgery. Bone infection, abscess and fistula near the symphysis can be visualized with proper imaging, most frequently with MRI. For most patients in this cohort surgical debridement combined with a minimum of 6 weeks antibiotic treatment resulted in pain relief, improved walking ability and a low recurrence rate.

1 Introduction

Septic arthritis and osteomyelitis of the pubic symphysis (SAS) are rare conditions, representing less than one percent of all cases of osteomyelitis cases (el Mezouar et al., 2014), and affect different groups of patients by several distinct aetiologies (Dudareva et al., 2017). Patients typically present with multiple comorbidities and with long-term pubic pain as the major complaint (Dudareva et al., 2017). The sources of infection are most often intra-abdominal or pelvic, e.g., following gastrointestinal, gynaecological, or urological surgery, or osteoradionecrosis following pelvic radiotherapy. The infection causes osseous destruction, edema and/or abscesses in the pubic symphysis and surrounding muscles. The resulting distinct pubic pain is often ascribed as postoperative related or associated with previous radiotherapy. Some mistake the symptoms as osteitis pubis, a noninfectious inflammatory condition affecting the pubic symphysis, previously described in patients undergoing urologic procedures, following trauma, in pregnancies and in athletes with groin pain (Gomella and Mufarrij, 2017). The diagnosis of SAS is commonly missed or delayed due to the infrequency of the disease and its variable presentation, resulting in patients repeatedly being bounced between specialties before correct diagnosis (Alaya et al., 2017). This may lead to an unintended subtle progression of the infection making the treatment more difficult. Due to its rare presentation, previous studies on SAS patients have predominantly been case reports focusing on the outcome after antibiotic treatment or surgical treatment.

This single-center retrospective study reports a series of 26 consecutive patients surgically treated for SAS. With this study, we aim to draw attention to these rare conditions, elucidating and discussing risk factors, diagnosis, bacteriology, and surgical and antibiotic management.

2 Methods

2.1 Study settings and participants

Twenty-six consecutive patients surgically treated at the Department of Orthopaedic Surgery, Aarhus University Hospital, between 2009 and 2020 were included.

SAS was defined as having pain in the pubic area, radiographic changes in the pubic region, as well as positive cultures or pus when debrided. Diagnostic delay was defined as the time from onset of clinical symptoms documented in the patient files and/or radiographic changes until SAS was diagnosed.

Patient files, radiology and microbiological cultures were retrieved from medical paper reports (2009 to 2012) and digital medical reports (Systematic columna, version 32.1) (2013 to 2021). Through the digital medical platform it was possible to identify patient admittances to other hospitals and read the patient records to identify relapse of infection. Patient records were screened for recurrence until 1 March 2021 or death. Data were handled according to the regulations of the Danish Data Protection Agency and approved by Central Denmark Region (registration number 1-45-70-14-20).

2.2 Surgical management

A bladder catheter was inserted to empty the bladder and locate the urethra. In supine position, the pubic symphysis was accessed through a Pfannenstiel incision or a lower laparotomy depending on the cicatrice from former surgery. The symphysis anatomy identification was typically difficult due to pus, granulation tissue, and breakdown of the fibrocartilaginous disc and the ligaments (including the arcuate ligament). Blunt Hohmann retractors were placed on the anterior and posterior side of the symphysis, followed by joint and infected juxta-articular bone removal with Luer forceps. The pubic bone, rami superior and inferior were debrided with curettage of all necrotic and infectious bone. Abscesses were surgically drained intraoperative or perioperative with ultrasound guided drainage. Careful hemostasis in the retropubic

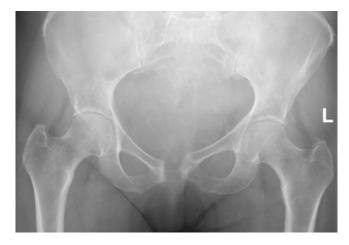

Figure 1. Patient with wide symphysis resection after SAS debridement. At the 6 weeks follow-up, the patient was able to stand on one leg and walk with two crutches. The examination was performed at the Department of Radiology, Aarhus University Hospital, Denmark.

area (fossa Retzius) was performed. Due to early cases with postoperative hematoma, a 14 d surgical drain was routinely placed in the retropubic area and removed after 2–3 d. The area was washed with isotonic saline solution, and 1–2 representative tissue samples from the infected area were collected using a sterile technique. A 10×10 cm GENTA-COLL sponge containing 200 mg gentamicin sulfate was placed in the debrided area, and intravenous antibiotic 1500 mg cefuroxime was administered. One surgeon (Klaus Kjær Petersen) performed all the surgeries, but most surgical procedures were joint ventures with surgeons from relevant specialties.

Postoperative aftercare included patient immobilization for two days to avoid bleeding in the debrided area. Later the patients were mobilized with crutches or with a walking frame. Patients who underwent a wide resection of the symphysis (Fig. 1) and patients with former radiotherapy were susceptible to pelvic insufficiency fracture and had a restricted rehabilitation program with reduced weight-bearing the first 6 weeks.

2.3 Antibiotic treatment

Antibiotics were paused $\geq 7 d$ before surgery unless continuous administration was needed due to bacteremia.

After surgical debridement, all patients were administered empiric intravenous cefuroxime 1500 mg three times a day until microbiological culture report, and hereafter antibiotic treatment was guided according to the antibiotic sensitivity. The patients received intravenous antibiotics for a total of 2 weeks and oral antibiotics for 4 weeks. If the culture report was negative but intraoperative pus present, empiric antibiotic continued for 6 weeks. In collaboration with a microbiology specialist, the duration of the antibiotic treatment was

(a)

prolonged if the patient had other infection foci or slow clinical/biochemical response.

2.4 Statistics

Data were collected in an Excel spreadsheet (Microsoft, Redmond, Washington) and analyzed using the Excel software. All data were considered to be non-parametric and reported as median values and range.

3 Results

3.1 Patient characteristics

The cohort comprised 10 females and 16 males with a median age of 70.5 years (range: 48 to 89) at the time of the primary surgery. Symptoms were severe suprapubic/pubic pain (n = 26), gait difficulties (n = 10), and intermittent fever (n = 9), and one patient had a sinus tract. Diagnostic delay was between 1 and 12 months. Patient characteristics are presented in Table 1. Four patients died during this study period. No patients died of SAS. Patients were clinically evaluated in the orthopedic outpatient clinic median 1.5 (range: 0.5 to 7) months after final surgery. Median follow-up period was 18.5 months (range: 8 to 144.5 months).

3.2 Radiographic results

Patients were examined using combined imaging modalities (Fig. 2); the results are presented in Table 1. Magnetic resonance imaging (MRI) (n = 24), computer tomography (CT) scan (n = 17) and/or positron emission tomography (PET)/CT (n = 10) imaging presented bone destructions/erosion in the pubic symphysis (n = 14), bone marrow edema in the pubic rami (n = 17), joint accumulation (n = 16) and abscess around the symphysis (n = 12). Five patients had a fistula communicating with the symphysis from the resected prostate area (n = 2) and the bladder (n = 3).

3.3 Microbiology results

The distribution of cultures is displayed in Table 1. *Staphylococcus aureus, Escherichia coli* and *Enterococcus faecalis* were the most common pathogens. Nine patients received intravenous or oral antibiotics at the time of surgery, but only one of the nine patients had a negative culture. In total eight cultures were negative even though intraoperative pus was present.

3.4 Treatment and outcome

Twenty-one patients were sufficiently treated for SAS after single-stage surgery and received at least 6 weeks of postoperative antibiotic treatment. Five patients had revision surgery, of which one patient underwent two revisions (Table 2).

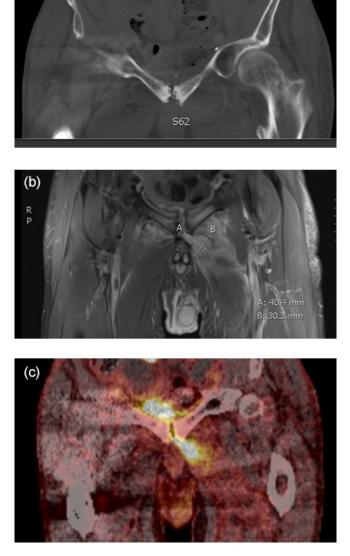

Figure 2. Example of three coronal diagnostic images before surgery from the same patient suggesting SAS diagnosis. (a) CT scan displaying osseous destruction in the symphysis. (b) MRI displaying an intramuscular abscess left to the symphysis. (c) PET/CT with increased FDG uptake in the symphysis and adjacent areas. The examinations were performed at the Department of Radiology and the Department of Nuclear Medicine and PET-Centre, Aarhus University Hospital, Denmark.

Four of the 26 surgical SAS debridements included the construction of a Bricker bladder by urologists, and one procedure included the mobilization of a vertical rectus abdominis musculocutaneous (VRAM) flap by plastic surgeons. Six patients (including three of the revised patients) were diagnosed with an insufficiency fracture in the pelvic ring (four patients had received radiotherapy). In comparison to their experiences before surgery, 23 patients reported re-

26 urology	25 medicine	24 urology	23 urology	22 urology	21 urology	20 urology	19 gastroe	18 urology	17 urology	16 urology	15 orthopedic	14 infection	13 urology	12 urology	11 medicine	10 urology	9 urology	8 urology	7 orthopedic	6 urology	5 gynaecology	4 urology	3 medicine	2 gynaecology	1 urology	department
							gastroenterology a																			H
tetraplegia	none	prostate hypertrophy	prostate cancer	prostate cancer	prostate cancer	prostate cancer	anal cancer	prostate cancer	prostate cancer	prostate cancer	prostate hypertrophy	none	prostate cancer	prostate cancer	none	prostate cancer	bladder cancer	cervix cancer	prostate cancer	stress incontinence	vulva cancer	prostate hypertrophy	Colitis ulcerosa	vulva cancer	stress incontinence	conditions
suprapubic catheter	none	TURP surgery	prostectomy	prostectomy	prostectomy	prostectomy	radical anal surgery	TURP surgery	prostectomy	cryotherapy, Bricker bladder	TURP surgery, recent pelvic fracture	none	prostectomy	prostectomy	none	TURP surgery	cystectomy, Bricker bladder	hysterectomy	none	bladder reconstruction	cancer surgery	TURP surgery, penile implant	no	vulvectomy	mesh surgery	cu.Ser)
no	no	no	yes	yes	yes	yes	yes	yes	yes	yes	по	no	yes	no	no	yes	yes	yes	yes	no	missing	missing	missing	missing	missing	therapy
2	2	6	ω	ω	2	-	3	6	4	2	-	missing	2	6	2	3	2	2	4		ы	8	12	1.5	12	delay (months)
CT + MRI	CT + MRI + PET/CT	CT + MRI + PET/CT	MRI	CT + MRI	MRI	MRI	CT + MRI	CT + MRI + PET/CT	CT + MRI	CT + MRI	CT + MRI	CT + MRI + PET/CT	CT + MRI + PET/CT	MRI + PET/CT	CT + MRI	CT	MRI	CT + MRI + PET/CT	CT + MRI	MRI	MRI + PET/CT	MRI + PET/CT	MRI + PET/CT	CT	CT + MRI	00
bone + marrow + abscess	joint + abscess + increased FDG	bone + marrow+ abscess + in- creased FDG	joint + marrow + abscess	joint + marrow + fistula	bone + joint + marrow	joint + marrow	joint + marrow + abscess	joint + marrow + fistula + in- creased FDG	bone + marrow + fistula	bone + joint + marrow	joint + marrow + abscess	joint + marrow + abscess + in- creased FDG	bone + joint + marrow + sinus + increased FDG	bone + joint + increased FDG	bone + joint + marrow + abscess	fistula	bone + abscess	bone + joint+ marrow + abscess	bone + joint + marrow + abscess	joint + marrow + fistula	bone + abscess	missing	missing	bone	missing	results
Escherichia coli	none	Enterobacteria cloacae	Citrobacter koseri	Enterococcus faecalis	Enterococcus faecalis	Staphylococcus aureus	Streptococcus	none	Pseudomonas aeruginosa	Enterococcus faecalis, coagulase-negative staphylococci, Bacteroides fragilis, Klebsiella pneumoniae	Staphylococcus aureus, coagulase-negative staphylococci	Staphylococcus aureus	Streptococcus (polyculture), Escherichia coli	none	Salmonella species	Enterococcus faecalis	none	Enterococcus faecalis	coryneform bacteria, coagulase-negative staphylococci	none	Bactervides	none	Staphylococcus aureus	Fusobacteria	Escherichia coli	THE COLONIA
yes	paused	paused	paused	paused	paused	paused	paused	paused	yes	yes*	yes*	yes*	paused	paused	paused	yes*	yes*	yes*	yes	unknown	unknown	unknown	unknown	unknown	unknown	, maorone
													revised				revised		revised			revised			revised	surgery

 Table 1. Patient characteristics, imaging and microbiological results.

R. L. Hansen et al.: Septic arthritis and osteomyelitis of the pubic symphysis

	Recu	none ^a	no da	coryn coagu staph	none ^a
e group.	Initial microbiology	Escherichia coli	none	none	none ^a
ecurrenc	Radio- therapy	ou	IIO	yes	yes
the infection r	Surgery in the pelvic area	mesh surgery	TURP surgery, penile implant	none	cystectomy + Bricker bladder
Table 2. Details of the infection recurrence group.	Predisposing conditions	stress inconti- nence	prostate hyper- trophy	prostate cancer	4 bladder cancer
Та		-	6	3	4
https://	doi.o	rg/10.519	4/jbji-7-	35-2022	

while 7 patients (3 patients had insufficiency fracture	res) still
had pain in the pelvic area and could walk using one	e or two
crutches.	
4 Discussion	

We report our experiences after surgically treating SAS in a series of 26 consecutive patients during a 12-year period. Key findings are the following:

duced pelvic pain and analgetic use at 6 weeks follow-up. Nineteen patients were able to walk without walking aids

- Patients exposed to previous surgery in the pelvic area and presenting with persistent pubic/ suprapubic pain should be suspected of SAS.
- MRI is an essential tool to support the SAS diagnosis and in the preoperative planning.
- A multidisciplinary approach is recommended in the diagnostic, surgical and antibiotic management of SAS.
- Surgical treatment of SAS is a potential curative treatment leading to reduced pelvic pain and ambulation within 6 weeks.
- Our antibiotic regimen involved intraoperative topical gentamycin, 2 weeks of intravenous following 4 weeks of oral antibiotics.

Demographic 4.1

All patients in our cohort suffered from pubic or suprapubic pain as the primary symptom, which is coherent with the previous findings (Ross and Hu, 2003; Becker et al., 2020). This is usually associated with pain localized to the groin, thigh and hip, presumably because of radiating pain along the hip adductors. However, symptoms can be vague, fever can be absent, or the pain can be localized to only the hip or the abdomen, all contributing to the potential diagnostic delay, that in our cohort was up to 1 year. Twenty-one patients were exposed to previous surgery in the pelvic or abdominal region, of which 11 patients had prostate cancer. In a case series of 10 patients with SAS after previous prostate cancer surgery, considerable time from onset of symptoms to correct diagnosis was also reported (Gupta et al., 2015). Other risk factors should make clinicians consider the SAS diagnosis: pelvic malignancies, recent urinary incontinence surgery and intravenous drug use (Ross and Hu, 2003). In our experience the most challenging patient had an advanced infection, previous radiotherapy, received anticoagulant and/or presented with fistula/sinus. All these factors led to wound healing problems, infectious hematoma, potential bone destruction and a need for collaboration with other specialties.

apy, prolonged wound

insufficiency fracture after radiother-

pelvic

mobi-

pain reduction, mobi-lized with walking aids

surgical revision

ŝ

ilium,

swelling along

neform bacteria,

ulase-negative

nylococci

MRI with signs of in-

fection in the symph-

/sis

none

well at follow-up

removal of infected

mplant

debridement and

ŝ

. ш

nfection in penile

atab

olant

Complications

Dutcome

Intervention

Months to recurrence none

relief, mobilized

pain

with walking aids

space with an abdomi

nal muscle flap

reduction of deadsurgical revision,

pain and swelling of the

of recurrence

obiology

irrent

Presentation

symphysis, CT display-ing bladder perforation

ing, the patient is living with a chronic sinus.

prolonged wound heal-

pain reduction

surgical revision, de-bridement and excision of sinus after 6 months

0.5

pain and swelling of the

non-hemolytic Strepto-

Streptococcus (polyculture), Escherichia coli

yes

prostectomy and Bricker

prostate cancer

ŝ

bladder

coccus, Escherichia

coli

¹ Received continuous antibiotics before revision surgery due to current infection. ^b Information not present in patient record.

symphysis and later re-

current sinus

fracture after radiother-

apy

pelvic insufficiency healing (5 months)

pain reduction, mobi-lized with walking aids

surgical revision

_

purulent surgical wound drainage

a

4.2 Imaging

The patients in our cohort were examined with different imaging modalities, for the reason that most patients were referred from other departments and hospitals with limited imaging options and/or limited knowledge concerning SAS. If the image was suspicious of SAS, but only visualized on CT or PET/CT, an MRI was performed, as soft tissue changes are easily visualized early in the course of the disease (Alaya et al., 2017), whereas pelvic radiographs/CT are relatively insensitive as bone changes occur later in the disease process (Cardoso et al., 2017). Furthermore, MRI provides important information about the adjacent tissues to the symphysis and their associated pathologies like abscess and edema. In our experience PET/CT was useful to identify other infection foci as the accuracy for diagnosing deep infection/osteomyelitis is good (sensitivity range between 86 %-94 % and specificity range 76 %-97 %; Govaert et al., 2017), albeit the capability to differentiate specific structures such as fistulas and abscess is low compared to MRI. Twentyfour patients were MRI scanned, which became the method of choice in our institution to support the diagnosis and for preoperative planning.

4.3 Multidisciplinary approach

Most patients were referred to our department as SAS developed as a complication to other predisposing conditions and/or after failed antibiotic treatment. Furthermore, five patients had fistulas connecting to the symphysis from the bladder or scar tissue after prostectomy, necessitating a need for the involvement of urology specialists. Recently, Becker et al. (2020) found that fistulas to the pubic symphysis had a hazard ratio of 5.1 for treatment failure; however only one patient with fistula in our cohort had recurrence of infection and developed a chronic sinus tract. We do recommend a multidisciplinary approach with radiologist, microbiologist and relevant surgical specialties depending on the predisposing condition leading to SAS, as some patients require surgery in adjacent organs, e.g., bladder or flap surgery. This recommendation is in line with several recently published papers (Gupta et al., 2015; Dudareva et al., 2017; Becker et al., 2020; Shu et al., 2021), and the teamwork will most likely reduce morbidity and postoperative complications after SAS surgery

4.4 Surgical treatment

Twenty-one patients were successfully treated with pubic bone and joint debridement, draining the joint abscess leading to reduced pubic pain within days and improved ambulation within weeks. There are no long-term studies describing the patient outcomes after SAS surgery, however; our results are similar to the early postoperative results by Gupta et al. (2015) describing reduced pelvic pain after SAS surgery. Seven patients in our cohort still used crutches and had residual pubic pain during walking at 6 weeks followup, which was partly due to insufficiency fracture of the pelvic ring. Even after wide pubic resections, symphyseal instability has not been described after SAS debridement (Gupta et al., 2015; Shu et al., 2021). This is in line with our results and may partly be explained by a restricted mobilization regimen during the fibrous healing of the debrided area. Five patients in our cohort underwent at least one revision surgery. Two revised patients had radiotherapy treatment for cancer near the pelvis prior to SAS surgery and presented with severe wound healing problems, which is a well-known complication to irradiation (Micha et al., 2006; Dormand et al., 2005). Two cases may have been avoided: (1) if wound drainage had been applied to evacuate postoperative hematoma and (2) if an inflatable penile implant near the infected site had been removed. This emphasizes the importance of sufficient dead-space management and foreign body removal in orthopedic infection surgery (Metsemakers et al., 2020a). Shu et al. (2021) used vancomycin- and tobramycin-impregnated polymethylmethacrylate (PMMA) beads to reduce the dead space after SAS debridement (Shu et al., 2021), whereas we attended the dead space with a gentamicin collagen sponge, which delivered high local antibiotic concentrations (Thomassen et al., 2020) but shrinks shortly after leaving an antibiotic saturated dead space. We believe this highlights the significance of aggressive surgical debridement with removal of necrotic and infected bone (Cierny and di Pasquale, 2006) and the importance of applying adjuvant topical antibiotic agents when dealing with osteomyelitis.

4.5 Microbiology and antibiotics

We collected tissues samples from all patients, and Staphylococcus aureus and Escherichia coli were the most common pathogens, which is similar to the findings from previous papers (Dudareva et al., 2017; Ross and Hu, 2003; Becker et al., 2020). In our cohort, 18 patients presented with a positive culture, whereas 8 patients were culture negative; but since intraoperative pus was present, they were considered infected. This is in line with the confirmatory criteria for fracture-related infections, stating that fistulas, intraoperative pus and/or pathogens identified from at least two deep tissue specimens are confirmatory signs (Metsemakers et al., 2018). Our proportion of negative cultures (8 out of 26) from SAS were higher than the Dudareva et al. (2017) proportion of negative cultures (8 out of 61) from osteomyelitis in pelvic bones (Dudareva et al., 2017). This may be explained by the circumstance that we only collected a few representative samples and not five intraoperative samples as suggested in recent published papers (Metsemakers et al., 2020b; Dudareva et al., 2017).

Some patients with SAS respond well to long-term antibiotic treatment and should as such not be treated operatively; however, it is suggested that > 50 % require surgical debridement (Ross and Hu, 2003). In cases with acute SAS (symptoms < 1 month) (Andole et al., 2011; Cardoso et al., 2017; el Mezouar et al., 2014; Alaya et al., 2017), systemic antibiotic should be considered as bone vascularity may not have been compromised and biofilm formation may not yet have developed (Zimmerli and Sendi, 2017). All of our patients had a diagnostic delay between 1 and 12 months, in which some had received antibiotics at their local hospital or referring department without infection control; thus they were not considered acutely infected. Due to infected implants, fistulas, lack of infection control and/or radiographic signs of severe infection, all patients were surgical debrided.

Following surgical debridement of SAS, the ideal duration of antibiotic therapy is not well described, but most papers concerning SAS recommend between 6-12 weeks (Gupta et al., 2015; Shu et al., 2021; Becker et al., 2020). The antibiotic therapy for fracture-related infections recommends 6 weeks of antibiotics in consolidated fracture osteomyelitis (Depypere et al., 2020), whereas chronic long bone osteomyelitis receives 6 to 12 weeks of antibiotics based on the results of the final culture (Spellberg and Lipsky, 2012; McNally et al., 2016). The OVIVA trial compared 6 weeks of intravenous with oral antibiotics after surgery of complex bone and joint infections and demonstrated non-inferiority of oral antibiotics, evaluated as treatment failure within 1 year (Scarborough et al., 2019). We found that most patients in our cohort responded well with debridement, topical gentamycin following 2 weeks of intravenous and 4 weeks of oral antibiotics based on the culture sensitivity results (Depypere et al., 2020). If prolonged antibiotic treatment is necessary, we recommend that the antibiotic strategy is planned in collaboration with a microbiologist.

4.6 Limitations

Although this study cohort, to the best of our knowledge, is the largest population surgically treated for SAS yet described, the population remains small and heterogeneous.

The cohort is included over a decade, and the retrospective study design allowed for inevitably changes in surgical procedures following the experiences of outcome. In this context, it is noteworthy that the main recurrences of infection occurred among the first patients included. We presume it was partly due to the surgical learning curve and the gradual establishment of a multidisciplinary team understanding SAS.

The clinical follow-up time was short as most patients were referred from other departments; nevertheless, all patients were seen in the orthopedic outpatient clinic after a median of 6 weeks by the operating surgeon (Klaus Kjær Petersen).

5 Conclusions

SAS are rare conditions, occurring often after pelvic surgery and presenting with symptoms such as pelvic pain and impaired gait. The extent and severity of the infection can be visualized by MRI. Treatment of choice is early surgical debridement, often in collaboration with surgeons from other relevant departments, followed by at least a 6-week antibiotic regimen. The antibiotic regimen should always be planned in collaboration with a microbiology specialist.

For most patients this resulted in pain relief, improved walking ability and a low recurrence rate.

Ethical statement. The paper is in agreement with the ICMJE Guidelines. The study was conducted in accordance with the Helsinki Declaration. Due to the retrospective design of the study, ethical approval was not mandatory according to local ethical guidelines. Data were processed and analyzed anonymously.

Data availability. Patient specific data cannot be provided without permission from the Danish Data Protection Agency.

Author contributions. KKP operated on all patients. RLH, KKP, ABB and MB gathered and interpreted the data. RLH drafted the manuscript. All authors read, revised and approved the manuscript.

Competing interests. The contact author has declared that neither they nor their co-authors have any competing interests.

Disclaimer. Publisher's note: Copernicus Publications remains neutral with regard to jurisdictional claims in published maps and institutional affiliations.

Review statement. This paper was edited by Parham Sendi and reviewed by three anonymous referees.

References

- Alaya, Z., Zaghouani, H., Osman, W., Hassini, L., Naouar, N., ben Ayèche, M. L., and Bouajina, E.: Septic arthritis of the pubis symphysis: clinical and therapeutic features, Pan. Afr. Med. J., 26, 215, https://doi.org/10.11604/pamj.2017.26.215.12204, 2017.
- Andole, S. N., Gupta, S., and Pelly, M.: Septic arthritis affecting pubic symphysis, BMJ Case Rep., 9, bcr0420114089, https://doi.org/10.1136/bcr.04.2011.4089, 2011.
- Becker, A., Triffault-Fillit, C., Valour, F., Boussel, L., Ruffion, A., Laurent, F., Senneville, E., Chidiac, C., and Ferry, T.: Pubic osteomyelitis: Epidemiology and factors associated with treatment failure, Med. Mal. Infect., 50, 684–688, https://doi.org/10.1016/J.MEDMAL.2019.10.012, 2020.

- Cardoso, L., Alves, P., Santos, F., and Ross, J. J.: Septic arthritis of the pubic symphysis, BMJ Case Rep., 2017, bcr2016216784, https://doi.org/10.1136/bcr-2016-216784, 2017.
- Cierny, G. and di Pasquale, D.: Treatment of chronic infection, J. Am. Acad. Orthop. Surg., 14, S105–S110, https://doi.org/10.5435/00124635-200600001-00025, 2006.
- Depypere, M., Kuehl, R., Metsemakers, W. J., Senneville, E., Mc-Nally, M. A., Obremskey, W. T., Zimmerli, W., Atkins, B. L., and Trampuz, A.: Recommendations for Systemic Antimicrobial Therapy in Fracture-Related Infection: A Consensus From an International Expert Group, J. Orthop. Trauma., 34, 30–41, https://doi.org/10.1097/BOT.000000000001626, 2020.
- Dormand, E. L., Banwell, P. E., and Goodacre, T. E. E.: Radiotherapy and wound healing, Int. Wound J., 2, 112–127, https://doi.org/10.1111/J.1742-4801.2005.00079.X, 2005.
- Dudareva, M., Ferguson, J., Riley, N., Stubbs, D., Atkins, B., and McNally, M.: Osteomyelitis of the Pelvic Bones: A Multidisciplinary Approach to Treatment, J. Bone Joint Infect., 2, 184–193, https://doi.org/10.7150/jbji.21692, 2017.
- el Mezouar, I., Abourazzak, F. Z., Mansouri, S., and Harzy, T.: Septic arthritis of the pubic symphysis: a case report, Pan. Afr. Med. J., 18, 149, https://doi.org/10.11604/pamj.2014.18.149.4421, 2014.
- Gomella, P. and Mufarrij, P.: Osteitis pubis: A rare cause of suprapubic pain, Rev. Urol., 19, 156, https://doi.org/10.3909/RIU0767, 2017.
- Govaert, G. A., Ipma, F. F., McNally, M., McNally, E., Reininga, I. H., and Glaudemans, A. W.: Accuracy of diagnostic imaging modalities for peripheral post-traumatic osteomyelitis – a systematic review of the recent literature, Eur. J. Nucl. Med. Mol. Imaging., 44, 1393–1407, https://doi.org/10.1007/S00259-017-3683-7, 2017.
- Gupta, S., Zura, R. D., Hendershot, E. F., and Peterson, A. C.: Pubic symphysis osteomyelitis in the prostate cancer survivor: clinical presentation, evaluation, and management, Urology, 85, 684– 690, 2015.
- McNally, M. A., Ferguson, J. Y., Lau, A. C. K., Diefenbeck, M., Scarborough, M., Ramsden, A. J., and Atkins, B. L.: Singlestage treatment of chronic osteomyelitis with a new absorbable, gentamicin-loaded, calcium sulphate/hydroxyapatite biocomposite: a prospective series of 100 cases, Bone Joint J., 98-B, 1289– 1296, https://doi.org/10.1302/0301-620X.98B9.38057, 2016.
- Metsemakers, W. J., Morgenstern, M., McNally, M. A., Moriarty, T. F., McFadyen, I., Scarborough, M., Athanasou, N. A., Ochsner, P. E., Kuehl, R., Raschke, M., Borens, O., Xie, Z., Velkes, S., Hungerer, S., Kates, S. L., Zalavras, C., Giannoudis, P. v., Richards, R. G., and Verhofstad, M. H. J.: Fracture-related infection: A consensus on definition from an international expert group, Injury, 49, 505–510, https://doi.org/10.1016/J.INJURY.2017.08.040, 2018.

- Metsemakers, W. J., Fragomen, A. T., Moriarty, T. F., Morgenstern, M., Egol, K. A., Zalavras, C., Obremskey, W. T., Raschke, M., and McNally, M. A.: Evidence-Based Recommendations for Local Antimicrobial Strategies and Dead Space Management in Fracture-Related Infection, J. Orthop. Trauma., 34, 18–29, 2020a.
- Metsemakers, W.-J., Morgenstern, M., Senneville, E., Borens, O., Govaert, G. A. M., Onsea, J., Depypere, M., Richards, R. G., Trampuz, A., Verhofstad, M. H. J., Kates, S. L., Raschke, M., McNally, M. A., Obremskey, W. T., and group, O. behalf of the F.-R. I. (FRI): General treatment principles for fracture-related infection: recommendations from an international expert group, Arch. Orthop. Trauma Surg., 140, 1013, https://doi.org/10.1007/S00402-019-03287-4, 2020b.
- Micha, J. P., Goldstein, B. H., Rettenmaier, M. A., Caillouette, J. T., Fee, M. J., and Brown 3rd, J. V.: Pelvic radiation necrosis and osteomyelitis following chemoradiation for advanced stage vulvar and cervical carcinoma, Gynecol. Oncol., 101, 349–352, 2006.
- Ross, J. J. and Hu, L. T.: Septic arthritis of the pubic symphysis: review of 100 cases, Medicine (Baltimore), 82, 340–345, https://doi.org/10.1097/01.md.0000091180.93122.1c, 2003.
- Scarborough, M., Li, H. K., Rombach, I., Zambellas, R., Walker, A. S., McNally, M., Atkins, B., Kümin, M., Lipsky, B. A., Hughes, H., Bose, D., Warren, S., Mack, D., Folb, J., Moore, E., Jenkins, N., Hopkins, S., Seaton, R. A., Hemsley, C., Sandoe, J., Aggarwal, I., Ellis, S., Sutherland, R., Geue, C., McMeekin, N., Scarborough, C., Paul, J., Cooke, G., Bostock, J., Khatamzas, E., Wong, N., Brent, A., Lomas, J., Matthews, P., Wangrangsimakul, T., Gundle, R., Rogers, M., Taylor, A., Thwaites, G. E., and Bejon, P.: Oral versus intravenous antibiotics for bone and joint infections: the OVIVA non-inferiority RCT, Health Technol. Assess., 23, 1–94, https://doi.org/10.3310/HTA23380, 2019.
- Shu, H. T., Elhessy, A. H., Conway, J. D., Burnett, A. L., and Shafiq, B.: Orthopedic management of pubic symphysis osteomyelitis: a case series, J. Bone Joint Infect., 6, 273–281, https://doi.org/10.5194/jbji-6-273-2021, 2021.
- Spellberg, B. and Lipsky, B. A.: Systemic antibiotic therapy for chronic osteomyelitis in adults, Clin. Infect. Dis., 54, 393–407, 2012.
- Thomassen, M. B., Hanberg, P., Stilling, M., Petersen, K. K., Søballe, K., Krag, L. B., Højskov, C. S., and Bue, M.: Local concentrations of gentamicin obtained by microdialysis after a controlled application of a GentaColl sponge in a porcine model, J. Orthop. Res., 38, 1793–1799, https://doi.org/10.1002/jor.24588, 2020.
- Zimmerli, W. and Sendi, P.: Orthopaedic biofilm infections, AP-MIS, 125, 353–364, https://doi.org/10.1111/APM.12687, 2017.